# Assessment of Osteoporotic Alterations in Brazilian Postmenopausal Women: A Retrospective Study

ISABELA GOULART GIL CHOI<sup>1</sup>, LUCIANA MUNHOZ<sup>2</sup>, EMIKO SAITO ARITA<sup>3</sup>

# ABSTRACT

**Introduction:** Peripheral Dual X-Ray Absorptiometry (DXA) has been recognized as convenient to assess Bone Mass Density (BMD) and fracture risk. Nevertheless, DXA is not largely available mainly in developing countries and early diagnosis in high-risk groups become impaired as the screening is not usually performed. Meanwhile, panoramic radiographs are commonly used in routine dentistry practice and mandibular cortical bone may reflect changes in bony architecture from other sites of skeleton.

**Aim:** To assess BMD by peripheral DXA and osteoporotic alterations in mandibular cortical bone by panoramic radiographs using Mandibular Cortical Index (MCI) in Brazilian women, according to age ranges.

**Materials and Methods:** The T-scores of peripheral DXA were assessed in 252 female patients considering eight age ranges. The relationship between age and T-scores were performed

by logistic regression. In addition, non-parametric correlations between MCI and peripheral DXA (pDXA) results were carried out with Spearman's test at a level of significance of 5%.

**Results:** The age-related bone loss showed to be less significant at distal site and markedly more evident in proximal sites. The higher T-score values at proximal radius was observed in 25-39 age range group; in 40-44 age range group for distal forearm and in 45-49 age range group at the proximal R+U site. For MCI test, interobserver and intraobserver reproducibility were confirmed for MCI categorical measurements (kappa=0.81, p=0.01). It was found different inverse correlations between MCI and the different forearm sites: stronger for proximal sites and weaker for the distal site.

**Conclusion:** Within the limitations of this study, we concluded that age-related bone loss is more evident in proximal forearm than in the distal forearm and MCI can express better inverse correlation with proximal forearm.

Keywords: Bone mineral density, Mandibular cortical bone, Panoramic radiography

## **INTRODUCTION**

Osteoporosis is a silent, slowly progressive systemic metabolic bone disease that leads to bone mineral microarchitecture deterioration resulting in Bone Mineral Density (BMD) decrease and in fragility fracture [1,2]. Although osteoporosis is a frequent disease, it is often undiagnosed and the consequent fractures are a relevant burden on societies worldwide. Fracture incidence varies widely among countries and there is not much information available towards the epidemiology of osteoporosis in Brazilian population [3].

The disease is more frequent in women, particularly in menopause. Approximately 30% to 50% of trabecular bone mass and 25%-30% of cortical bone are lost just before and after menopause [4]. Hence, age is considered a modification factor to BMD, as fragility fractures increase and BMD decreases with aging [1]. Due to fracture complications, patients may experience decreasing in life quality and increasing in mortality [5]. The most relevant predictive factor of mortality is poor health prior to osteoporotic fracture.

The main method to measure BMD and diagnose osteoporosis is spine and hip DXA [6]. It was first introduced commercially in 1987 as the successor of dual photon absorptiometry device [7]. DXA is a low-radiation examination, with good precision [8], which can be used to detect clinically unrecognized vertebral fracture [9].

Notwithstanding, peripheral DXA has also been recognized as convenient to assess BMD and fracture risk [10]. Nevertheless, DXA is not largely available mainly in developing countries. Therefore, the prevention of osteoporotic fractures by early diagnosis in highrisk groups is impaired as the screening is not usually performed [11]. Once diagnosed, pharmacological therapies and lifestyle modifications can be applied and fracture risk can be substantially decreased. Meanwhile, panoramic radiographs are commonly used in routine dentistry practice and requested for new patients at the beginning of dental treatments [12,13]. Mandibular cortical bone may reflect changes in bony architecture from other sites of skeleton, [12] since porosity due to reduction in BMD and shape modifications can be assessed by radiomorphometric indices on panoramic radiographs [14], as the MCI [15]. MCI is valuable for screening patients at osteoporosis risk and it is inversely correlated with systemic BMD [14,15].

Fracture incidence varies widely among countries and there is not much information available towards the epidemiology of osteoporosis in Brazilian population [3,16]. Furthermore, Brazil is a developing country and population has limited access to DXA; MCI may be widely applied to screen patients with high risk of low BMD. Thus, this study aims to assess and compare BMD in a sample of Brazilian women according to age ranges using peripheral DXA. Additionally, it aims to analyse the correlation between MCI and peripheral DXA of each site of the forearm.

# **MATERIALS AND METHODS**

## **Study Participants**

In this retrospective study, a total of 252 women were selected and divided in eight groups, according to age ranges, as described in [Table/Fig-1] (ages from 25 to 83 years). Age range was selected according to the convenience sample available, but excluding women younger than 25-year-old. All patients willing to participate in this study signed an informed consent form. This research was conducted with female patients referred for dental treatment at the Dentistry School in the University of São Paulo, Brazil, during the period from October 2010 to December 2014. This study was

approved by the Ethics Committe on Research of the Faculty of Dentistry, University of São Paulo (FR358902). The guidelines of Helsinki Declaration of 1975 (revised in 2000) were followed in this investigation.

Ethics Committee in Research of the Faculty of Dentistry, University of São Paulo, Brazil.

Age Range (Years)	N	Age (Years)	Weight (kg)	Height (m)	BMI (kg/ m²)	Proxi- mal Ra- dius (T Score)	Distal R+U (T Score)	Proxi- mal R+U (T Score)
25-39	15	34.06 (3.77)	59.07 (8.89)	1.61 (0.1)	22.87 (2.97)	-1.21 (0.97)	-0.31 (0.84)	-1.33 (0.99)
40-44	27	41.81 (3.33)	64.53 (11.52)	1.59 (0.08)	25.56 (4.16)	-1.3 (0.96)	-0.03 (1.17)	-1.26 (0.93)
45-49	32	47.53 (2.47)	67.78 (9.85)	1.6 (0.07)	26.38 (4.12)	-1.24 (0.95)	-0.22 (0.91)	-1.24 (0.88)
50-54	38	51.84 (2.43)	66.08 (10.99)	1.59 (0.06)	26.22 (4.02)	-1.55 (1.06)	-0.39 (1.09)	-1.66 (0.87)
55-59	38	56.63 (1.82)	68.47 (11.09)	1.58 (0.08)	27.39 (3.91)	-1.8 (1.21)	-0.9 (1.01)	-1.94 (1.13)
60-69	62	61.8 (1.47)	66.63 (15.15)	1.57 (0.07)	26.88 (4.7)	-2.98 (1.34)	-1.54 (1.01)	-3.05 (1.34)
70-83	40	73.7 (3.59)	61.88 (10.18)	1.55 (0.07)	25.79 (4.33)	-3.67 (1.47)	-1.95 (0.95)	-3.79 (1.44)
55-59 60-69 70-83	38 62 40	(2.43) 56.63 (1.82) 61.8 (1.47) 73.7 (3.59)	68.47 (11.09) 66.63 (15.15) 61.88 (10.18)	1.58 (0.08) 1.57 (0.07) 1.55 (0.07)	27.39 (3.91) 26.88 (4.7) 25.79 (4.33)	-1.8 (1.21) -2.98 (1.34) -3.67	-0. (1.) (1.) (1.) -1. (0.)	.9 01) .54 01) .95 95)

and mean T score for each forearm site. The numbers highlighted denote the higher T-scores found for the different forearm sites.

#### Inclusion and exclusion criteria

Women from the city of São Paulo who live in the community near to the university who had undergone panoramic radiographic examination for initial dental evaluation at the beginning of dental treatment and peripheral DXA for screening osteoporosis were included. Patients filled out a form with personal information (such as age, weight and height), lifestyle habits (alcohol, exercises practice, tobacco use) and complete medical history (menopause period, medication intake, comorbidities).

The presence of metabolic diseases or history of medication intake affecting bone metabolism (for instance: bisphosphonate or glucocorticoids) as well as tobacco or alcohol chronic use, were considered as an exclusion criteria.

#### **Dual X-ray absorptiometry**

Bone densitometry measurements were carried out with peripheral DXA (pDEXA, Norland, Norland Medical Systems, Inc., White Plains, NY, USA). The radiation dose was less than 0.03 mSv for each examination. Patients were diagnosed as normal or with low BMD/ osteoporotic based on BMD values of the forearm of non-dominant hand, according to a criteria report of a World Health Organization (WHO) study Group for normal (T score > -1.0), osteopenic/low BMD (T score, -1.0 to -2.5) and for osteoporotic bone (T-score < -2.5 SD) [17]. Values of three different sites were collected: proximal radius, proximal radius and ulna (R+U) and distal radius.

### **Panoramic Radiographs**

All digital panoramic radiographic images were obtained using the same panoramic X-ray unit (Kodak 8000, Eastman Kodak Company, Rochester, United States of America), with the same exposure conditions (60 kV, 4 mA, 0.5-mm copper filter). Evaluation of panoramic radiographs were performed using the software Image J (National Institute of Health, Bethesda, MD, USA). Radiographs with technical failures or pathological alterations (such as cystic lesions or tumors) in the area of interest were not included.

#### **Mandibular Cortical Index**

The MCI was evaluated by the appearance of the cortical bone from the mandibular endosteal margin below the mental foramen to the second inferior molar region, using Klemetti E et al., classification on both sides of mandible (right and left) [15]. The appearance of the endosteal margin in the inferior mandibular cortex was classified as follows:

C1 = Normal, with well-defined endosteal margin without porosity or lacunar resorption (oval-shaped radiolucency near and above the margin or in the margin);

C2 = Moderately eroded, with lacunar resorption or endosteal linear cortical residues; multiple lacunar resorptions;

C3 = Severely eroded, with clear lacunae or linear cortical residues or erosions observed. Endosteal margin is poorly evident.

A schematic drawing, (based on the previous published figure that illustrates MCI classification) [16] of the aforementioned classification and its correspondent categories, and an example of each category of this classification is available on [Table/Fig-2].

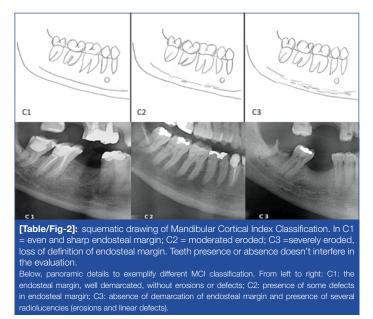

## **Correlation between MCI and peripheral DXA**

Three observers with expertise in oral radiology and previous experience in MCI performed the MCI classification. Intraobserver reliability was assessed between measurements performed seven days apart to eliminate memory bias. Then, the correlation was performed considering each site of peripheral DXA individually.

## STATISTICAL ANALYSIS

Logistic regression was accomplished regarding the relationship between age and T-scores. For the MCI test, intraobserver reproducibility and interobserver reliability were confirmed for MCI categorical measurements (kappa). In addition, non-parametric correlations between MCI and T-scores of the proximal and distal forearms sites were carried out with Spearman's test. All statistical analyses were performed at a level of significance of 5%, using IBM SPSS Statistics version 17.0, SPSS<sup>®</sup>, Inc, Chicago, IL.

## RESULTS

A total of 252 women were evaluated in eight different groups according to age ranges, as described in [Table/Fig-1]. Assessment according to age range and mean T-scores is also depicted in [Table/Fig-1], as well as comparison between groups in different sites of peripheral DXA.

### **Demographics**

The mean age of the enrolled 252 Brazilian women was 56.42±11.61 years, and their mean Body Mass Index (BMI) was 26.25±4.14 kg/m<sup>2</sup>. Demographic data divided into different age groups is demonstrated in [Table/Fig-1].

#### **Statistical Analysis: Logistic Regression**

Regression analysis results performed to assess the relationship between BMD and age for each forearm site, are demonstrated in [Table/Fig-3,4].

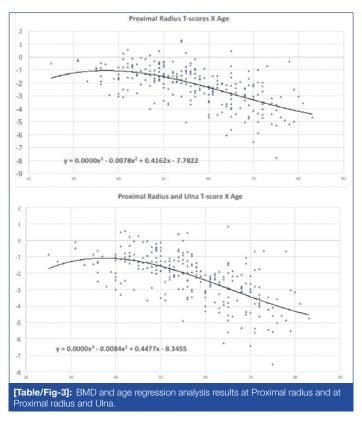

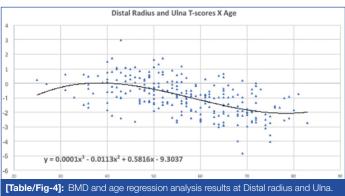

Age-related bone loss was less significant at distal forearm, as demonstrated in [Table/Fig-4] and markedly more severe in proximal sites, as observed in [Table/Fig-3].

The higher T-score values at the proximal radius were observed in 25-39 age range group; in 40-44 age range group for distal forearm and in 45-49 age range group at the proximal R+U site.

#### **Correlation between MCI and peripheral DXA**

Interobserver and intraobserver reproducibility were confirmed for MCI categorical measurements (kappa=0.81, p=0.01).

Different inverse correlations were found between MCI and the different forearm sites: stronger for proximal sites and weaker for the distal site as depicted in [Table/Fig-5].

MCI X T-score								
Proximal Radius	Distal Radius	Proximal R+U						
r= -0.50 p <0.0001	r= -0.38 p <0.0001	r= -0.50 p <0.0001						
[Table/Fig-5]: MCI and T-scores correlation to forearm for each site. Abbreviations: MCI: Mandibular Cortex Index R+U: Radius and Ulna								

## DISCUSSION

Osteoporosis diagnosis is primarily based on the detection of decreased BMD. Peripheral DXA and an adequate clinical evaluation can be used in the disease diagnosis [18]. Forearm measurement is the oldest method of bone densitometry, but the number of publications related to values of peripheral densitometry is surprisingly low [19]. The prevalence of the disease, as well as the mortality due to a fragility fracture [20], increase with aging [1].

Osteoporosis is more prevalent in postmenopause women particularly due to the expressive oestrogen decrease [21], which plays a significant role in bone remodeling physiology [22]. Women bone mass decreases with aging, mainly after menopause period [4]. The main factor that contributes to the development of postmenopausal osteoporosis is the peak of bone mass at younger ages [4]. The average menopause age is variable between the populations. Among Brazilian women the average of last menstrual period is about 47 to 51-year-old [23].

The relationship between age and bone loss was shown by this study: as women ages, BMD decreases in all forearm sites. The proportion of trabecular bone increases in the distal direction along the radius [24], and this fact might explain the lower T-score values found in proximal sites when compared to the distal forearm, which is similar to what has been previously noticed in other studies [25]. Pouilles JM et al., aimed to evaluate pDXA measurement of the forearm to predict low axial BMD in 234 French women, and found the prevalence of osteoporosis to range from 3.4% (distal forearm) to 14.1% (proximal) which is comparable to our results and to other previous studies [25-27].

However, despite these evidences, a previous report found that age-related bone loss was less severe at the proximal radius when compared to the distal forearm [24]. In this latter study, Meszaros S et al., aimed to compare the diagnostic consequences of using either an international or a local Hungarian reference database in peripheral densitometry. They concluded that the BMD of the proximal site was almost twice that at the distal site, and the difference between the regions increased with age, as the age-related bone loss was less severe at the proximal radius [24].

The higher T-score values for proximal radius were observed in the 25-39 age range group and for distal forearm in the 45-49 age range group in the present study; a different age range BMD peak from 30 to 40 years old in all peripheral sites was observed in an another research [24]. As the BMD is influenced by geographical and social circumstances [24], a difference among the populations is expected.

Systemic low BMD can lead to alterations in mandible, especially in the mandibular cortex [28] that can be assessed in panoramic radiographs by radiomorphometric indices, such as MCI. The negative correlation between MCI and T-score in proximal sites of peripheral DXA found in this study evidences the use of panoramic radiography, which is often requested for new patients at the beginning of dental treatments [13], as a useful tool for assessing patients at risk for osteoporosis [15]. This finding is in agreement with previous studies in different populations and women using central DXA [15,29,30]. Nevertheless, a weak inverse correlation was found between MCI and T-score in the distal forearm. To our knowledge, this is the first study that considered the distal site in MCI correlation. The higher T-scores values at distal R+U observed might explain this weak inverse correlation; furthermore, the percentage of trabecular bone in the distal forearm remains approximately constant with age [31].

## LIMITATION

The limitations of the present study are the retrospective design and the small sample size. Larger population-based prospective studies are recommended to clarify the difference between Brazilian women BMD according to age ranges and different sites in peripheral DXA. Another limitation is that no data on the relationship between the forearm BMD and the BMD of other skeletal sites were compared.

## CONCLUSION

Within the limitations of this study, it was concluded that age-related bone loss is more evident in the proximal forearm than in the distal forearm. Furthermore, MCI can express a better inverse correlation with peripheral DXA at the proximal forearm than with the distal forearm.

#### REFERENCES

- [1] Gullberg B, Johnell O, Kanis JA. World-wide projections for hip fracture. Osteoporos Int. 1997;7(5):407-13.
- [2] Edwards MH, Dennison EM, Aihie Sayer A, Fielding R, Cooper C. Osteoporosis and sarcopenia in older age. Bone. 2015;80:126-30.
- [3] Pinheiro Mde M, Eis SR. Epidemiology of osteoporotic fractures in Brazil: What we have and what we need. Arg Bras Endocrinol Metabol. 2010;54(2):164-70.
- [4] Riggs BL, Melton LJ. Involutional osteoporosis. N Engl J Med. 1986;314(26):1676-86.
- [5] Liem IS, Kammerlander C, Raas C, Gosch M, Blauth M. Is there a difference in timing and cause of death after fractures in the elderly? Clin Orthop Relat Res. 2013;471(9):2846-51.
- [6] Choi YJ. Dual-energy x-ray absorptiometry: Beyond bone mineral density determination. Endocrinol Metab (Seoul). 2016;31(1):25-30.
- [7] Sim LH, van Doorn T. Radiographic measurement of bone mineral: Reviewing dual energy x-ray absorptiometry. Australas Phys Eng Sci Med. 1995;18(2):65-80.
- [8] Zengin A, Prentice A, Ward KA. Ethnic differences in bone health. Front Endocrinol (Lausanne). 2015;6:24.
- [9] Muszkat P, Camargo MB, Peters BS, Kunii LS, Lazaretti-Castro M. Digital vertebral morphometry performed by DXA: A valuable opportunity for identifying fractures during bone mass assessment. Arch Endocrinol Metab. 2015;59(2):98-104.
- [10] Hans DB, Shepherd JA, Schwartz EN, Reid DM, Blake GM, Fordham JN, et al. Peripheral dual-energy X-ray absorptiometry in the management of osteoporosis: The 2007 ISCD Official Positions. J Clin Densitom. 2008;11(1):188-206.
- [11] Gillespie CW, Morin PE. Trends and disparities in osteoporosis screening among women in the United States, 2008-2014. Am J Med. 2017;130(3):306-16.
- [12] Taguchi A. Triage screening for osteoporosis in dental clinics using panoramic radiographs. Oral Dis. 2010;16(4):316-27.
- [13] The Selection of Patients for Dental Radiographic Examinations: American Dental Association / U.S. Department of Health and Human Services; 2012 [cited 2017 March 31st]. Available from: https://www.fda.gov/Radiation-EmittingProducts/ RadiationEmittingProductsandProcedures/MedicalImaging/MedicalX-Rays/ ucm116504.htm.
- [14] Taguchi A, Sanada M, Krall E, Nakamoto T, Ohtsuka M, Suei Y, et al. Relationship between dental panoramic radiographic findings and biochemical markers of bone turnover. J Bone Miner Res. 2003;18(9):1689-94.
- [15] Klemetti E, Kolmakov S, Kroger H. Pantomography in assessment of the osteoporosis risk group. Scand J Dent Res. 1994;102(1):68-72.
- [16] Munhoz L, Aoki EM, Cortes ARG, de Freitas CF, Arita ES. Osteoporotic alterations in a group of different ethnicity Brazilian postmenopausal women: An observational study. Gerodontology. 2018.

- [17] Assessment of fracture risk and its application to screening for postmenopausal osteoporosis. Report of a WHO Study Group. World Health Organ Tech Rep Ser. 1994;843:01-129.
- [18] Ekman A, Michaëlsson K, Petrén-Mallmin M, Ljunghall S, Mallmin H. DXA of the hip and heel ultrasound but not densitometry of the fingers can discriminate female hip fracture patients from controls: A comparison between four different methods. Osteoporos Int. 2001;12(3):185-91.
- [19] Wu XP, Liao EY, Zhang H, Shan PF, Cao XZ, Liu SP. Establishment of BMD reference plots and determination of peak BMD at multiple skeletal regions in mainland Chinese women and the diagnosis of osteoporosis. Osteoporos Int. 2004;15(1):71-79.
- [20] Klop C, van Staa TP, Cooper C, Harvey NC, de Vries F. The epidemiology of mortality after fracture in England: variation by age, sex, time, geographic location, and ethnicity. Osteoporos Int. 2016;28(1):161-68.
- [21] Braidman IP, Davenport LK, Carter DH, Selby PL, Mawer EB, Freemont AJ. Preliminary in situ identification of estrogen target cells in bone. J Bone Miner Res. 1995;10(1):74-80.
- [22] Lindsay R, Hart DM, Forrest C, Baird C. Prevention of spinal osteoporosis in oophorectomised women. Lancet. 1980;2(8205):1151-54.
- [23] Pinheiro MM, Ciconelli RM, Jacques NeO, Genaro PS, Martini LA, Ferraz MB. The burden of osteoporosis in Brazil: Regional data from fractures in adult men and women--the Brazilian Osteoporosis Study (BRAZOS). Rev Bras Reumatol. 2010;50(2):113-27.
- [24] Mészáros S, Berko P, Genti G, Hosszú E, Keszthelyi B, Krasznai I, et al. Comparative evaluation of local and international reference databases for forearm densitometry: Different impacts on diagnostic decisions. J Clin Densitom. 2006;9(4):445-53.
- [25] Pouilles JM, Tremollieres FA, Martinez S, Delsol M, Ribot C. Ability of peripheral DXA measurements of the forearm to predict low axial bone mineral density at menopause. Osteoporosis Int. 2001;12(1):71-76.
- [26] Arlot ME, Sornay-Rendu E, Garnero P, Vey-Marty B, Delmas PD. Apparent preand postmenopausal bone loss evaluated by DXA at different skeletal sites in women: The OFELY cohort. Journal of bone and mineral research : The official journal of the American Society for Bone and Mineral Research. 1997;12(4):683-90.
- [27] Abrahamsen B, Hansen TB, Jensen LB, Hermann AP, Eiken P. Site of osteodensitometry in perimenopausal women: correlation and limits of agreement between anatomic regions. Journal of Bone and Mineral Research. 1997;12(9):1471-79.
- [28] Dutra V, Devlin H, Susin C, Yang J, Horner K, Fernandes AR. Mandibular morphological changes in low bone mass edentulous females: Evaluation of panoramic radiographs. Oral Surg Oral Med Oral Pathol Oral Radiol Endod. 2006;102(5):663-68.
- [29] Singh SV, Aggarwal H, Gupta V, Kumar P, Tripathi A. Measurements in Mandibular Pantomographic X-rays and Relation to Skeletal Mineral Densitometric Values. J Clin Densitom. 2016;19(2):255-61.
- [30] Taguchi A, Tsuda M, Ohtsuka M, Kodama I, Sanada M, Nakamoto T, et al. Use of dental panoramic radiographs in identifying younger postmenopausal women with osteoporosis. Osteoporos Int. 2006;17(3):387-94.
- [31] Schlenker RA, VonSeggen WW. The distribution of cortical and trabecular bone mass along the lengths of the radius and ulna and the implications for in vivo bone mass measurements. Calcif Tissue Res. 1976;20(1):41-52.

#### PARTICULARS OF CONTRIBUTORS:

- 1. MSc, Department of Radiology, Dentistry School of the University of São Paulo, São Paulo, Brazil.
- 2. DDS, Department of Radiology, Dentistry School of the University of São Paulo, São Paulo, Brazil.
- 3. Associate Professor, Department of Radiology, Dentistry School of the University of São Paulo, São Paulo, Brazil.

#### NAME, ADDRESS, E-MAIL ID OF THE CORRESPONDING AUTHOR:

Dr. Isabela Goulart Gil Choi,

2227 Lineu Prestes Avenue, Zip Code: 05508-000, São Paulo, Brazil. E-mail: isabelaggilchoi@gmail.com

FINANCIAL OR OTHER COMPETING INTERESTS: None.

Date of Submission: Oct 24, 2017 Date of Peer Review: Jan 25, 2018 Date of Acceptance: Mar 05, 2018 Date of Publishing: May 01, 2018